**Fig. 1**  
PRIOR ART



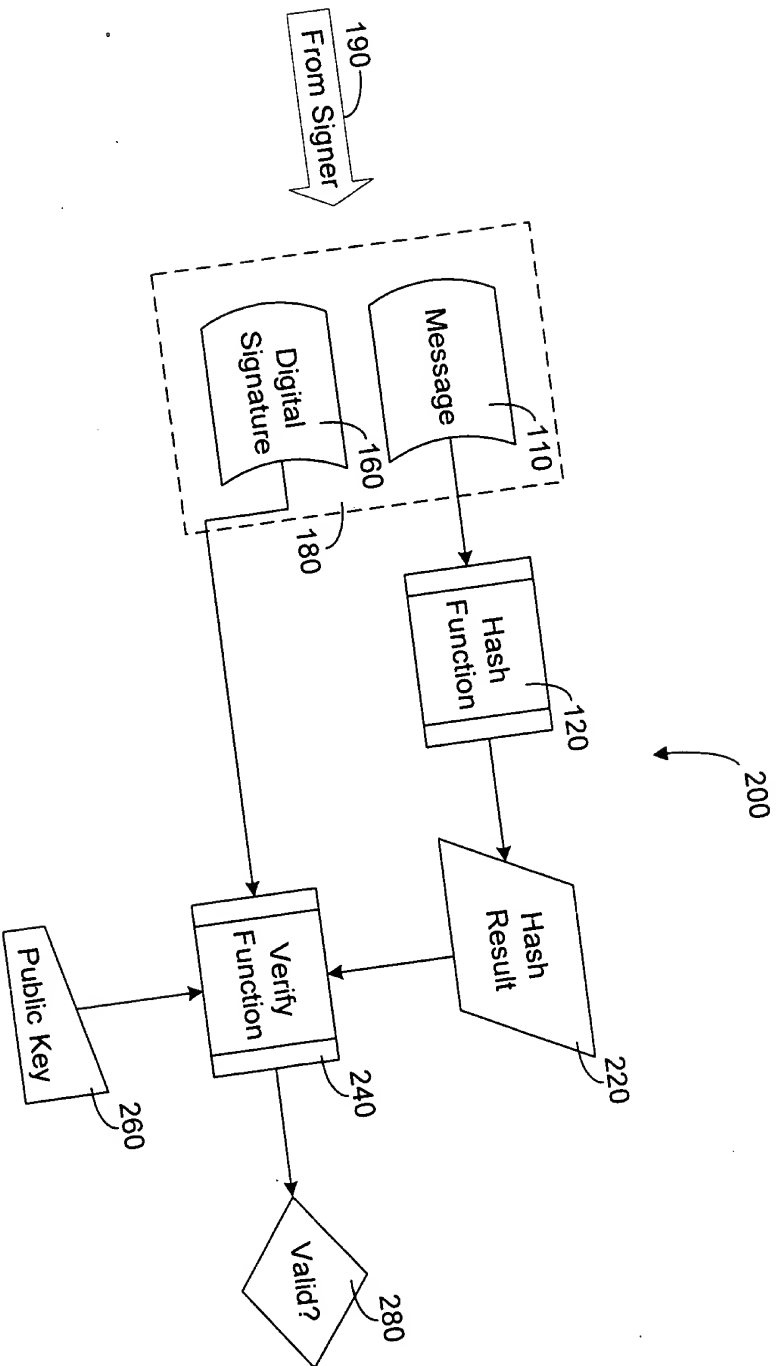

**Fig. 2**  
PRIOR ART

09509645 070300

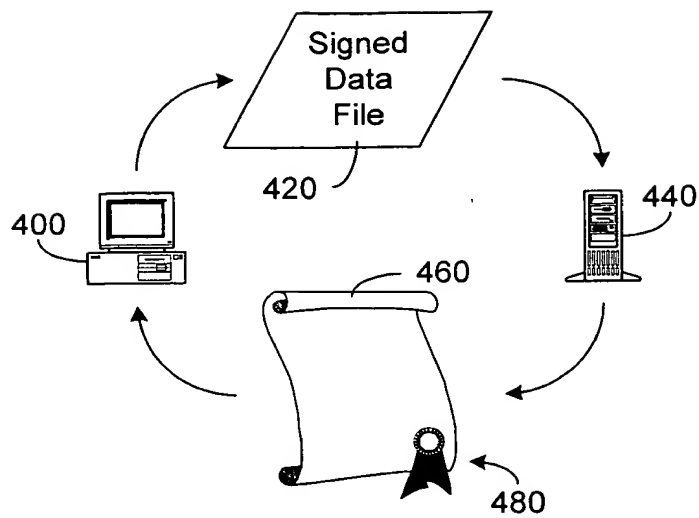

**Fig. 4**  
PRIOR ART



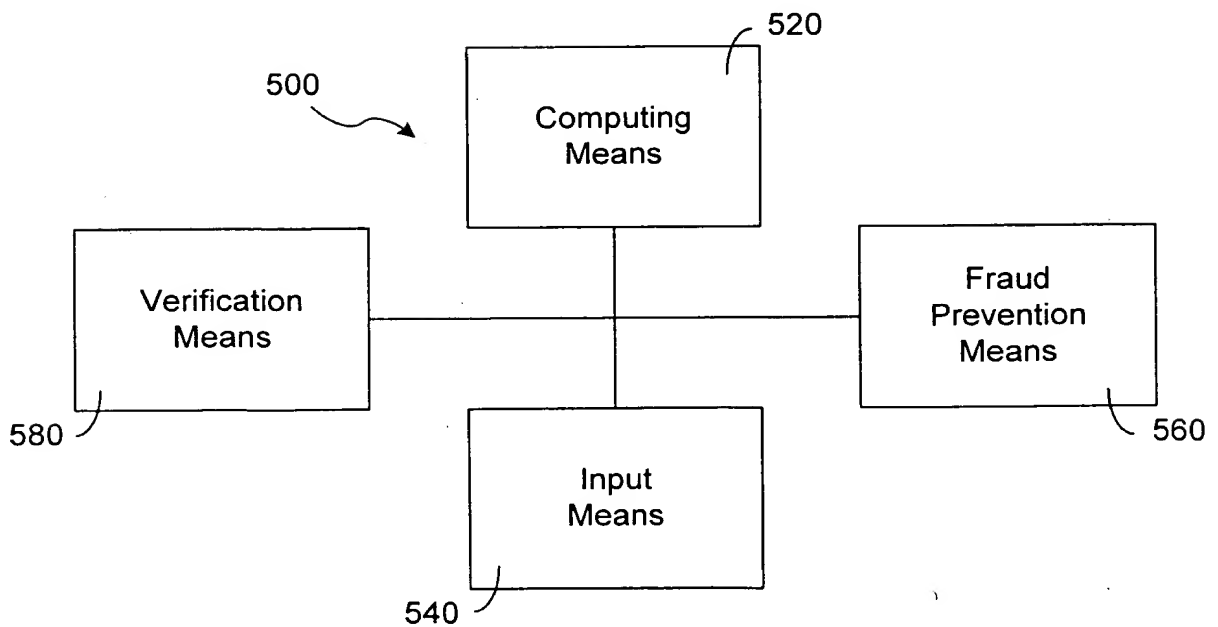

**Fig. 5**



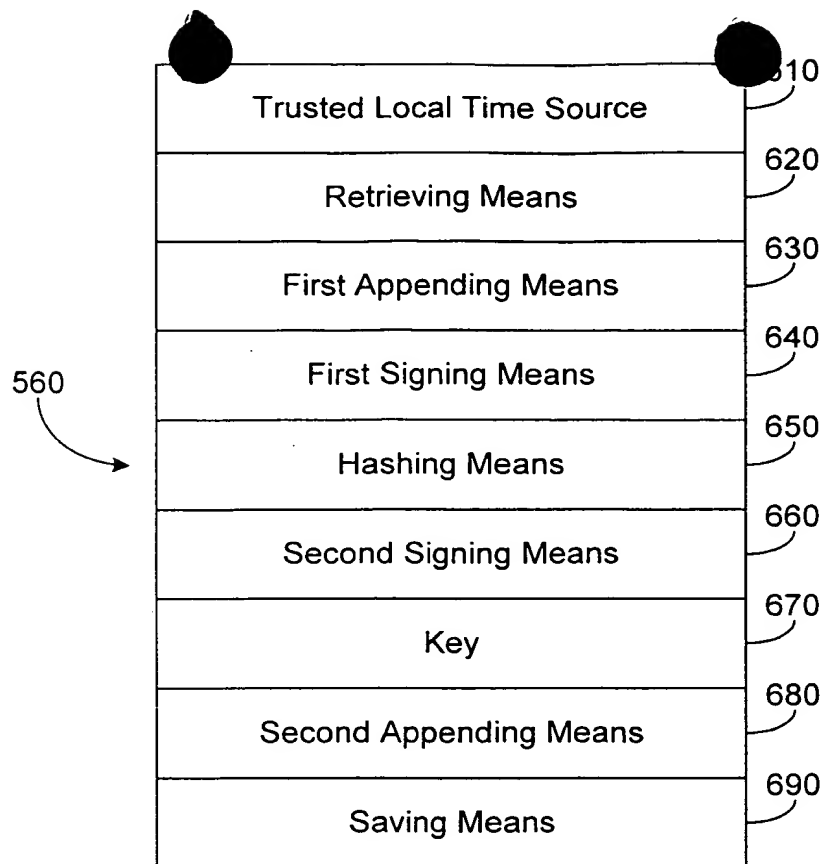

**Fig. 6**



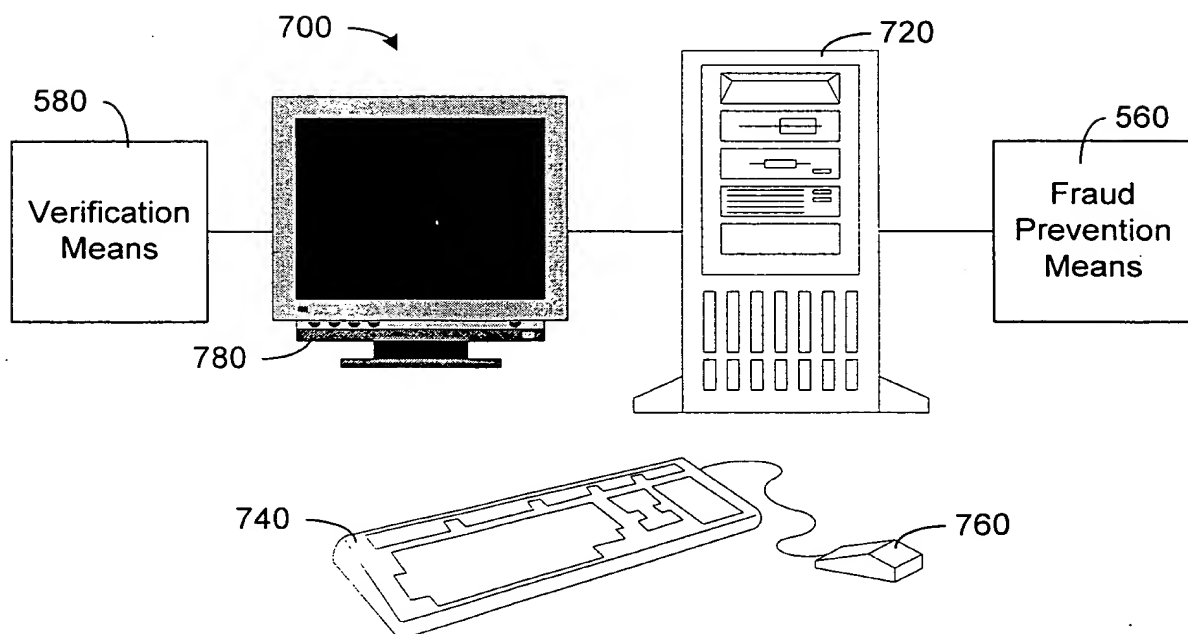

**Fig. 7**



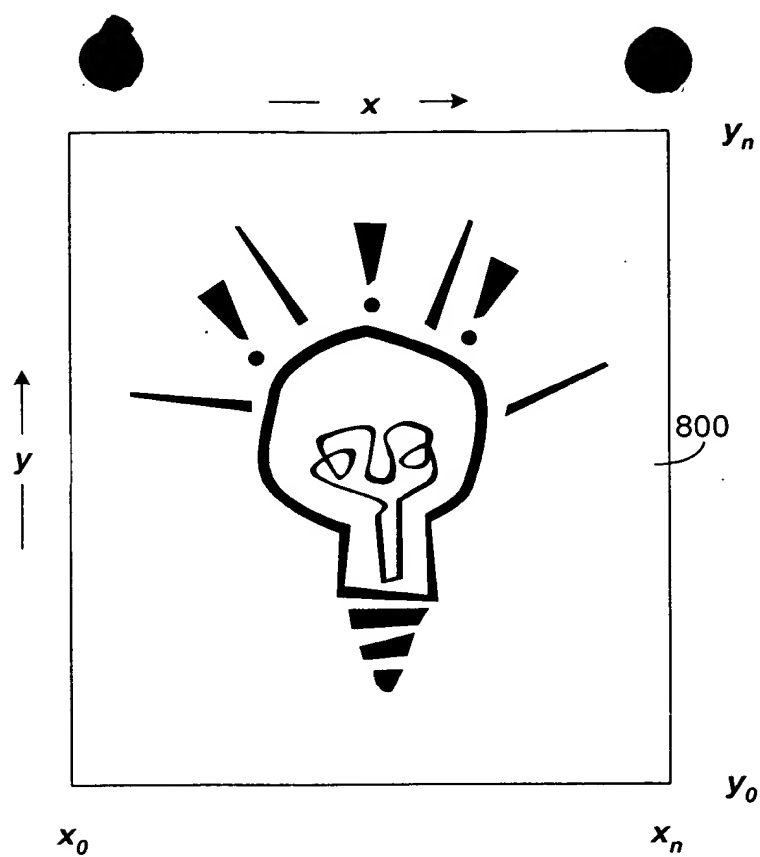

**Fig. 8**

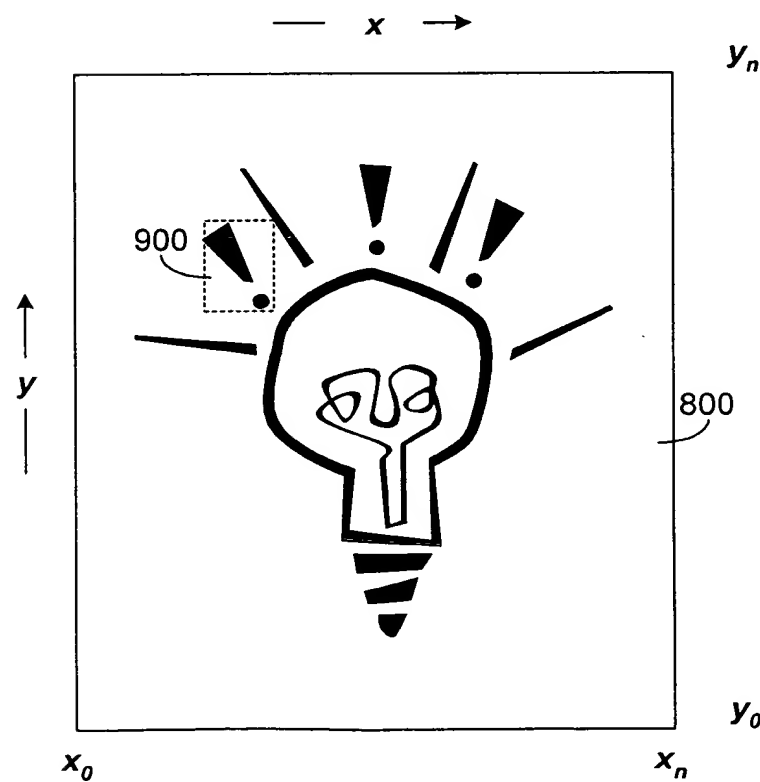

**Fig. 9**

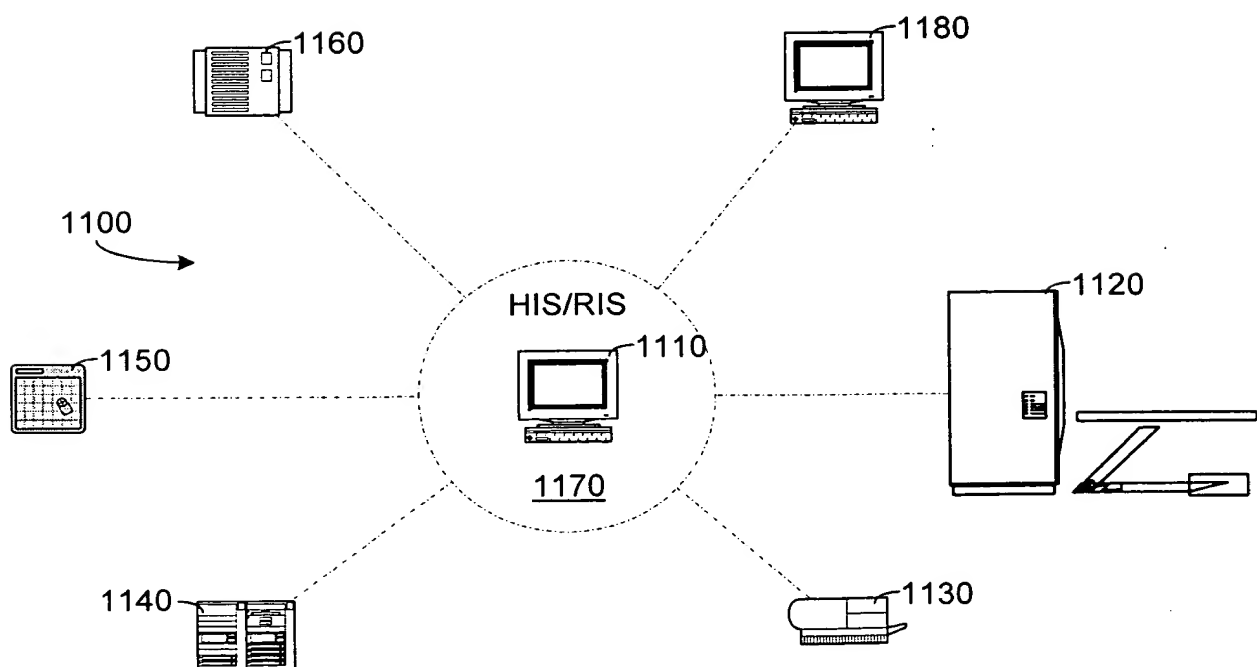

Network User

Network User



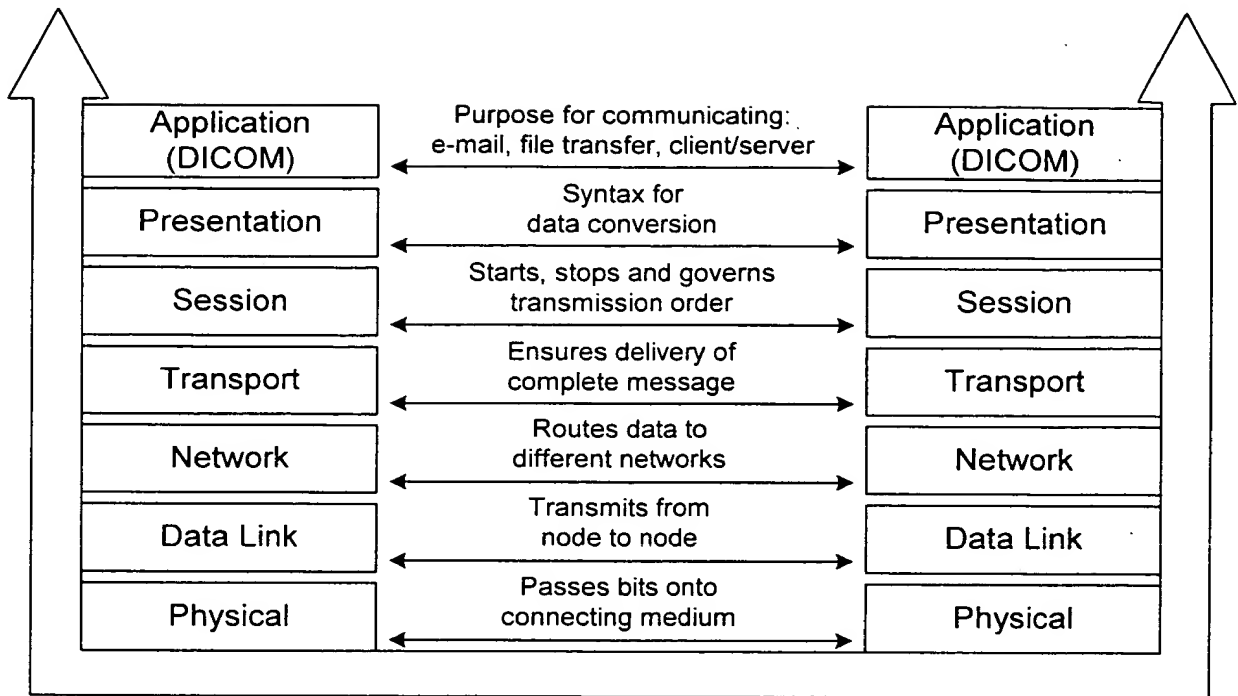

**Fig. 12**



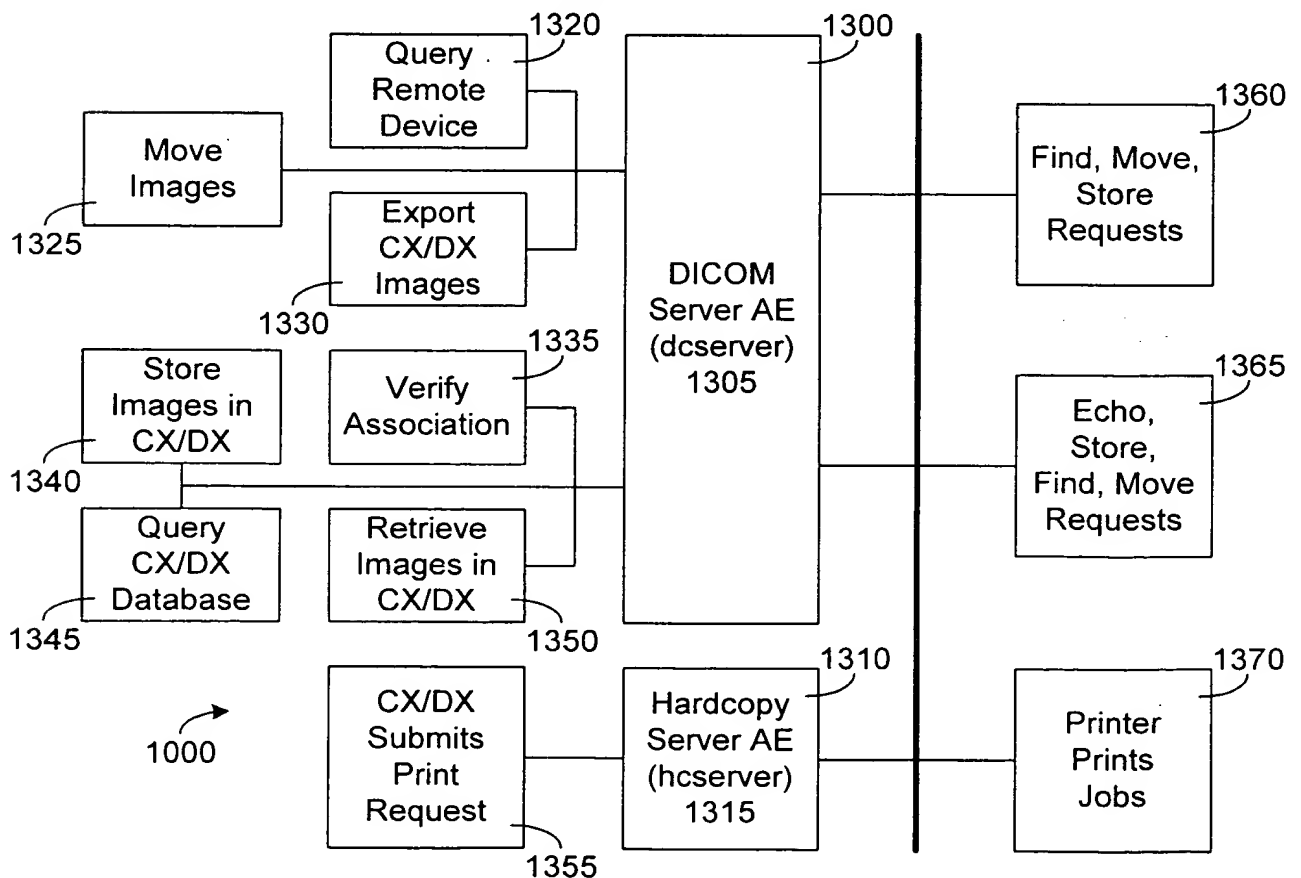

**Fig. 13**



This is an axial CT scan of the abdomen. A large, well-defined, hypodense (darker) mass is visible in the right upper quadrant, occupying a significant portion of the liver. The mass is labeled with '1500' and '1510' in the upper right corner. A white scale bar is present in the lower right corner.

**Fig. 16**